Clinical Research

Short-term outcomes of mitomycin C-augmented excisional bleb revision with capsulectomy for failed Ahmed glaucoma valve

Bar Davidov, Shimon Kurtz, Ilona Mohilevtseva, Michael Waisbourd, Rony Rachmiel

Glaucoma Center, Department of Ophthalmology, Tel Aviv Sourasky Medical Center, Affiliated to the Sackler Faculty of Medicine, Tel Aviv University, Tel Aviv 64239, Israel

Correspondence to: Rony Rachmiel. Department of Ophthalmology, Tel Aviv Sourasky Medical Center, 6 Weizmann Street, Tel Aviv 64239, Israel. rony.rachmiel@ gmail.com

Received: 2021-08-22 Accepted: 2021-12-09

Abstract

• **AIM:** To report short-term outcomes of mitomycin C-augmented excisional bleb revision with capsulectomy (ERC) after Ahmed glaucoma valve (AGV) failure.

• **METHODS:** Patients who underwent ERC procedures between January 2017 and December 2019 with a minimum follow-up of 6mo were evaluated retrospectively for indications of AGV and AGV implantation to ERC interval. The number of anti-glaucoma medications (AGMs), intraocular pressure (IOP) and best corrected visual acuity (BCVA) were recorded at baseline, 1, 7, 30, 90, and 180d. Intra- and postoperative complications were also recorded. Positive outcome was defined as IOP≤21 mm Hg with or without AGMs.

• **RESULTS:** Fourteen eyes [14 patients, median age 69.5y, interquartile range (IQR) 61.3-80] were included. Pseudoexfoliative glaucoma (*n*=5, 36%) was the most common form of glaucoma. The median AGV implantation to ERC interval was 8.8mo (IQR 3.91-43.67). At 6mo, the median number of AGMs decreased from 3.0 (IQR 3.0-4.0) to 2.0 (IQR 1.5-3), the median IOP decreased from 26 mm Hg (IQR 22-29) to 16.5 mm Hg (IQR 13.75-20) and there was no significant change in BCVA. The success rate at 6mo was 92.9%. The Kaplan-Meier cumulative probability of survival was 93%, 79%, 64%, and 64% at 1wk, and 1, 3, and 6mo, respectively. No intraoperative complications were identified. Postoperative complications were identified in 5 eyes (36%), which were resolved spontaneously during the first week following ERC.

• **CONCLUSION:** ERC has a high success rate for shortterm management of AGV failure. A longer follow-up study is required to determine long-term cumulative failure rates.

• **KEYWORDS:** glaucoma; Ahmed; bleb; capsulectomy; mitomycin C

DOI:10.18240/ijo.2022.06.12

Citation: Davidov B, Kurtz S, Mohilevtseva I, Waisbourd M, Rachmiel R. Short-term outcomes of mitomycin C-augmented excisional bleb revision with capsulectomy for failed Ahmed glaucoma valve. *Int J Ophthalmol* 2022;15(6):947-953

INTRODUCTION

▶ laucoma is the leading cause of global irreversible blindness worldwide, and poses a considerable public health threat^[1-4]. The only method thus far proven effective in preventing the development of glaucomatous optic neuropathy or reducing its progression is lowering of intraocular pressure (IOP)^[2]. The use of glaucoma drainage devices (GDDs) for refractory glaucoma has greatly increased worldwide during the last 20y^[5-6]. Moreover, GDD surgery had lower failure rates and a decreased need for additional glaucoma surgery compared to trabeculectomy in the tube versus trabeculectomy (TVT) study, as well as failure rates similar to those of trabeculectomy in the Primary TVT study^[7]. Failure rates of GDD implantation, however, were reportedly as high as 29.8%-53% in several large clinical trials, and bleb fibrosis with encapsulation leading to a hypertensive phase (HTP) was reportedly the main reason for uncontrolled high IOP after Ahmed glaucoma valve implantation (AGVI). Higher rates of HTP were reported in valved tubes, such as the Ahmed glaucoma valve (AGV), than in non-valved tubes, such as the Baerveld tube. Significantly higher levels of cytokines [e.g., transforming growth factor- β (TGF- β), chemokines CCL-2, CXCL1, etc.] and different types of interleukins were found in the aqueous from encysted blebs following tube shunt implants^[8-9]. Their high concentration in cases of higher IOP levels suggests that their levels increase along with an increase in the IOP, and raises the possibility that encysted blebs form

cytokines^[8-9]. It is speculated that this higher rate is related to the stimulation of fibrosis by pro-inflammatory cytokines in the first aqueous humor, which is instantly filtered in valved shunts, such as the AGV, as opposed to a delayed filtration of ligated non-valved implants.

There is no consensus on the management of uncontrolled high IOP after AGVI. Among the available options are aqueous suppressant glaucoma medications, such as beta blockers, carbonic anhydrase inhibitors, and alpha-2 agonists, which reduce the surface tension inside the bleb around the tube's plate^[10-11]. Lower pressure inside the bleb and lower surface tension may improve percolation of fluids through the formed capsule around the plate and thus reduce the cytokine production resulting from mechanical stress caused by increased IOP inside the bleb^[8-9]. Surgical procedures aimed at lowering IOP after AGV failure include bleb needling, sequential insertion of a GDD and cyclophotocoagulation^[12-15]. Since the capsule around the GDD plate is thick and impermeable, excisional bleb revision may offer a simple, less invasive and relatively safe alternative to the current surgical options. Data on the success and complications of ERC, however, are scant^[12-16]. This study was designed to report the short-term outcome of ERC in the management of uncontrolled IOP due to encapsulation following AGVI by evaluating the success rate, change in IOP levels, number of anti-glaucoma medications (AGMs) and complications.

SUBJECTS AND METHODS

Ethical Approval The Tel Aviv Medical Center institutional review board approved the study protocol and waived patient consent for this retrospective study. The research adhered to the tenets of the Declaration of Helsinki.

This retrospective case series included adult patients with a failed superotemporal AGV (model FP7; New World Medical, Rancho Cucamonga, LA, USA) due to an encapsulated cyst. All patients underwent an ERC procedure at the Tel Aviv Medical Center (Tel Aviv, Israel) during a 3-year period (January 2017- December 2019) with a follow-up of at least 6mo. The preoperative evaluation and ocular examination included patients' demographics, number of AGMs, indications for AGVI, best corrected visual acuity (BCVA) and IOP levels. The intraoperative evaluation included the documentation of complications and failures. Postoperative ocular examinations were scheduled at 1 and 7d, and 1, 3, and 6mo postoperatively. They included documentation of the postoperative complications, number of AGMs, the BCVA, and the IOP. Intraoperative complications were defined as tube truncation, intraocular hemorrhage and scleral perforation. Postoperative complications were defined as tube exposure or erosion, surgical wound leakage, hyphema, transient corneal edema, shallow anterior chamber, uveitis as well as visually

devastating complications, including malignant glaucoma, endophthalmitis, persistent hypotony and suprachoroidal hemorrhage. AGV failure was defined when there was an IOP of \geq 21 mm Hg despite optimal tolerated medical therapy.

The excisional bleb revision with capsulectomy and mitomycin C (ERC) was performed under local anesthesia by topical oxybuprocaine hydrochloride 0.4% and subconjunctival injection of lidocaine 2%. A traction suture (Vicryl 6-0, Ethicon Limited, Edinburgh, UK with a BV needle, W9500) was used to rotate the globe inferiorly to improve visualization. A 4 mm incision was performed at the conjunctiva 8-9 mm from the limbus and 2 mm along the lateral nasal or temporal edge of the plate (Figure 1A). The underlying Tenon capsule was opened separately (Figure 1B). Careful hemostasis with cautery was conducted as needed. At least 50% of the entire capsular surface, including the area above the plate, was excised and removed using a crescent knife and Westcott scissors (Figure 1C). A careful dissection was needed to remove fibrovascular tissue from the valve outlet area and create a new space for future filtering. Balanced salt solution was injected into the tip of the tube by means of a 30G needle on a 1 mL syringe to evaluate tube flow and valve re-functioning. Viscoelastic material, sodium hyaluronate 1% (Biolon) was injected into the anterior chamber and retained there if shallowing was observed. Mitomycin C (0.15 mL, 0.4 mg/mL) was injected with a 1 mL syringe with a 27-gauge needle around the AGV plate and under the capsular remnant. It was irrigated 2min afterwards with balanced salt solution over the surgical area (Figure 1D). At the end of the procedure, the conjunctiva and Tenon capsule were carefully closed in 2 separate layers with 8-0 polyglactin sutures (Vicryl 8-0, Ethicon Limited, Edinburgh, UK; Figure 1E-1F). Vicryl 8-0 with a round head BV needle is strong enough to tightly close the Tenon and conjunctiva without leaks, buttonholes or subsequent inflammation. At the end of the operation, the patients received one drop of atropine 1%, dexamethasone 0.1% and ofloxacin 0.3%. The treated eye was patched with a plastic shield.

All surgical procedures were performed by a single experienced glaucoma surgeon (Rachmiel R). At the end of the procedure, topical ofloxacin (0.3%) was administered 4 times daily for 5d, and topical dexamethasone (0.1%) was administered 4 times daily for 5d and then tapered down every 5d.

Categorical variables were reported as numbers and percentages. Continuous variables were evaluated for normal distribution by means of histograms and reported as median and interquartile range (IQR). Changes in the IOP and number of medications during the follow-up were assessed with the Friedman test. The Wilcoxon signed ranks test was used to compare each time point to preoperative values. A Kaplan-Meier curve was used to describe surgical failure during the follow-up

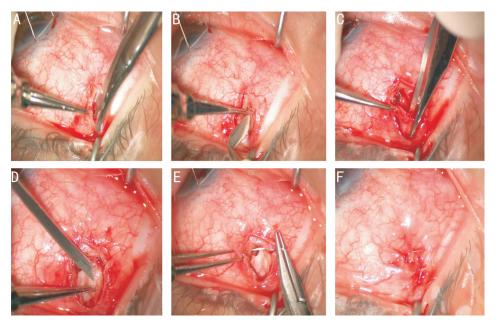

Figure 1 Mitomycin C-augmented excisional bleb revision with capsulectomy surgical technique A: Conjuctival incision; B: Tenon incision followed by capsular incision; C: Excision of at least 50% of the capsular area; D: Mitomycin C injection; E: Tenon suturing; F: Conjunctival suturing.

period. The univariate Cox regression was used to study the association between age and positive surgical outcome. The Mann-Whitney test was applied to compare the change in the IOP percentage between the female and male patients. Spearman's rank correlation coefficient was employed to study the association between age and change in the IOP percentage. All statistical tests were 2-sided, and P<0.05 was considered statistically significant. SPSS software was used for all statistical analyses (IBM SPSS Statistics for windows, ver. 24, IBM corp., Armonk, NY, USA, 2016).

RESULTS

A total of 14 patients (14 eyes) of 7 males and 7 females whose median age was 69.5y (IQR 61.3-80y) underwent ERC during the study period. Patient demographics, including types of glaucoma and surgical history, are presented in Table 1. Pseudoexfoliative glaucoma (n=5, 36%) was the most common form of glaucoma. AGVI was the first ophthalmic surgery in one eye, while the other 13 had a history of ophthalmic surgery. AGVI was the first glaucoma surgery in 12 eyes (86%), while 2 eyes (14%) had a previous glaucoma procedure (both consisting of a combined cataract-trabeculectomy surgery; Table 1).

The median interval between AGVI to ERC was 8.8mo (IQR 3.91-43.67mo). The median IOP decreased from 26 mm Hg (IQR 22-29 mm Hg) to 16.5 mm Hg (IQR 13.75-20 mm Hg, P<0.01) at the 6-month follow-up (Table 2). The median number of AGMs decreased from 3 (IQR 3-4) to 2 (IQR 1.5-3, P<0.01) at the 6-month follow-up. The median IOP and the AGMs at baseline and during follow-up are presented in Table 2. Reduction in IOP levels and the number of AGMs

Table 1 Demographic and clinical characteristics of the study patients

Characteristics	n (%)
Age, y, median (IQR)	69.5 (61.3-80)
Sex	
Male	7 (50)
Female	7 (50)
Glaucoma diagnosis	
PXF glaucoma	5 (36)
POAG	2 (13)
NVG	2 (14)
ICE syndrome	2 (14)
Uveitic glaucoma	1 (7)
Aphakic glaucoma	1 (7)
PACG	1 (7)
AGVI-ERC interval, mo, median (IQR)	8.8 (3.91-43.67)
Surgical history	
Any previous surgery	
Yes	13 (93)
No	1 (7)
Previous non-glaucoma eye surgery	
Yes	11 (79)
Phacoemulsification	11 (79)
IOL exchange	1 (7)
Pars plana vitrectomy	1 (7)
Penetrating keratoplasty	1 (7)
No	3 (21)
Previous glaucoma surgery	
Yes	2 (14)
Combined trabeculectomy + phacoemulsification	2 (14)
No	12 (86)

AGVI-ERC interval: Ahmed glaucoma valve implantation-excisional bleb revision with capsulectomy and mitomycin C interval; ICE syndrome: Iridocorneal endothelial syndrome; IOL: Intraocular lens; IQR: Interquartile range; NVG: Neovascular glaucoma; PACG: Primary angle-closure glaucoma; POAG: Primary open angle glaucoma; PXF: Pseudoexfoliative; SLT: Selective laser trabeculoplasty.

т:	IOP mm Hg			Success rate	Number of AGMs		
Time	Mean±SD	Median (IQR)	P vs baseline	<i>(n)</i>	Mean±SD	Median (IQR)	P vs baseline
Baseline	26.93±5.43	26 (22.0-29.0)	-	-	3.21±0.802	3 (3-4)	-
1d	16.79±6.85	16 (11.5-23.5)	< 0.01	71.4% (10)	0	0	< 0.01
1wk	14.64±4.73	15.5 (11.75-17)	< 0.01	92.9% (13)	0	0	< 0.01
1mo	18.36 ± 5.032	17 (14.75-20.25)	< 0.01	85.7% (12)	0	0	< 0.01
3mo	16.5±3.32	16 (13.75-18.5)	< 0.01	85.7% (12)	1.21 ± 0.89	1.5 (0-2)	< 0.01
6mo	16.71 ± 3.45	16.5 (13.75-20.0)	< 0.01	92.9% (13)	2.14±1.35	2 (1.5-3)	< 0.01

Table 2 Intraocular pressure and anti-glaucoma medications at baseline and follow-up visits

AGMs: Anti-glaucoma medications; IOP: Intraocular pressure; IQR: Interquartile range; SD: Standard deviation.

was statistically significant at the 1- and 7-day, and 1-, 3- and 6-month follow-up visits (P < 0.01).

There was no statistically significant change in the median BCVA. The median logMAR at the 6-month follow-up was 1.3 (IQR 0.37-1.92) compared to 1.8 (IQR 0.37-2.3) at baseline (P<0.62). The ERC success rate was 71.4% (n=10), 92.9% (n=13), 85.7% (n=12), 85.7% (n=12), and 92.9% (n=13) at the 1- and 7-day, and 1-, 3- and 6-month follow-up visits, respectively (Table 2). The IOP at the 6-month follow-up had been maintained below 21 mm Hg without any AGMs in 3 eyes (21.42%). The Kaplan-Meier analysis of cumulative survival success for ERC is shown in Figure 2. The cumulative proportion of survival rate was 93%, 79%, 64%, and 64% at 1wk, and at 1, 3, and 6mo, respectively. We chose to omit the 1-day follow-up results in the Kaplan-Meier survival curve (Figure 2) since the IOP at that time is affected by various factors, such as lid edema, conjunctival injection and difficulties in measuring the IOP, none of which reflect surgical outcome.

At the 6-month follow-up, there was no correlation between the IOP percentage reduction and sex (P=0.26), the BCVA at admission (P=0.807), age (P=0.76), the number of glaucoma medications at baseline (P=0.167), or the IOP at baseline (P=0.025). Although not statistically significant, a higher IOP percentage reduction at 1mo (r=-0.508, P=0.063) and at 6mo (r=-0.486, P=0.078) tended to be associated with a longer interval between AGVI and ERC (Table 2 and Figure 3).

There were no intraoperative complications. None of the eyes were re-operated for glaucoma during the 6 postoperative months. Five of the 14 eyes (43%) exhibited early postoperative complications, including transient corneal edema (4 eyes, 28.6%) which might be explained by the corneal traction suture pulling the eye or possible mild erosion by the plastic drape while the eye was rotated downwards, and transient shallow anterior chamber which might be due to over filtering at the space created around the plate immediately following the surgery (one eye, 7.14%). All of these complications resolved spontaneously during the first week following revision. There were no tube or plate exposures as well as no leaks due to the tight tenon and

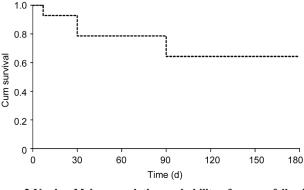

Figure 2 Kaplan-Meier cumulative probability of success following excisional bleb revision with capsulectomy and mitomycin C.

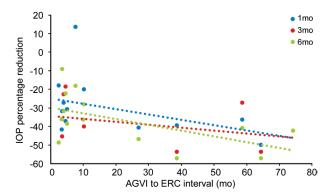

Figure 3 Correlation of the IOP percentage reduction with the interval between AGVI to ERC AGVI: Ahmed glaucoma valve implantation; ERC: Excisional bleb revision with capsulectomy and mitomycin C; IOP: Intraocular pressure; Blue, red and green dotted lines represent the correlation at 1, 3, and 6mo following ERC, respectively.

conjunctival closure. No visually devastating complications, such as endophthalmitis, persistent hypotony, phthisis bulbi or deterioration of visual acuity to no light perception were observed during the follow-up.

DISCUSSION

The findings of this retrospective, non-comparative, interventional case series study demonstrated the short-term effectiveness and safety of an ERC procedure designed to decrease the IOP in cases of AGV failure. The median IOP and number of AGMs was significantly decreased. The success rate at 6mo was 92.9%. No intraoperative complications and mild postoperative

complications were identified and resolved spontaneously during the first week of follow-up.

Several studies have shown that AGV is safe and effective in reducing IOP in patients with primary, secondary, and refractory glaucoma^[6]. Following a short-lived normal tension phase lasting from 7 to 10d, early IOP rise (so-called "hypertensive phase") is a common phenomenon after GDD implantation, appearing in 30%-80% of cases^[17-18]. Inadequate IOP control and bleb fibrosis were found in the Ahmed versus Baerveldt study to be more common in the AGV, as a valved GDD, than in the Baerveldt glaucoma implant^[19]. It was speculated that the higher rate of increased IOP is related to the stimulation of fibrosis by pro-inflammatory cytokines in the initial flow of aqueous humor, which is immediately filtered in valved shunts as opposed to the delayed filtration of ligated non-valved implants^[8]. In addition, the smaller plate surface of the AGV is more susceptible to restriction by fibrotic tissue^[7]. Aqueous humor contains various growth factors and pro-inflammatory cytokines, such as the TGF- β , the basic fibroblast growth factor (bFGF), epidermal growth factor (EGF), insulin-like growth factor-1 (IGF-1), chemokines (CCL-2, CXCL1, etc.) and different types of interleukins^[8,20]. These cytokines contribute to the wound-healing response, serving as chemotactic or mitogenic factors for fibroblasts forming a capsule^[21]. The collagen-rich capsule is responsible for the major resistance to aqueous humor flow through GDD. The postoperative IOP is poorly controlled by a thicker bleb^[22]. Significantly higher levels of cytokines were found in aqueous humor retrieved from encysted blebs following tube shunt implants in which the IOP was higher, suggesting that their levels increase with an increase in the IOP^[8]. It was also suggested that encysted blebs produce cytokines^[8].

To address this problem of scarring and dense capsule formation around a well-functioning GDD, the required procedure should involve a safe excision of the dense capsule combined with application of an anti-fibrotic $agent^{[23]}$, such as mitomycin C^[24], to prevent recurrent fibrosis. We injected 0.15 mL of 0.4 mg/mL mitomycin C at the site of the excised capsule followed by a 2-minute wash with saline solution.

The literature on doses and modes of application of Mitomycin C in glaucoma procedures is sparse^[25]. There are a few therapeutic techniques to remedy GDD failure as a result of excessive fibrosis. The most common management starts with AGMs when the IOP begins to rise above 15 mm Hg^[10-11,26], although there is evidence of benefits starting even as early as 10 mm Hg^[26]. Aqueous suppression medications, such as topical acetazolamide, alpha-2 agonists, and beta blockers are then administered. A surgical procedure is needed when the IOP is still above target. Bleb needling with an anti-fibrotic agent, such as mitomycin C or 5-fluorouracil (5-FU),

is a simple procedure which can be performed in an office setting. However, the reported results are disappointing and the procedure usually has to be repeated^[27]. Placement of a second GDD in the sub-Tenon or supra-Tenon space is a common management approach in the case of initial shunt failure^[28]. A second tube is usually placed in the lower quadrants of the eye globe, and the reported success rate is 59%-92.9% after 1y of follow-up^[29-30]. However, there is a high rate of corneal decompensation (16%-45%). Cyclophotocoagulation with a diode laser is a procedure usually carried out on advanced or end-stage glaucoma patients^[31]. It is a procedure with unpredictable results and bears its own risks of visual acuity deterioration, hypotony and phthisis bulbi, and is therefore usually reserved as a last resort.

Only few studies have described the efficacy of shunt revision and capsule excision, with success rates ranging from 42%-75%^[12,15,32-33]. Those studies had small numbers of patients, short follow-up periods and qualified success rates, similar to those in our study. However, they all differ from our study in their younger population (age range 37.6-57.9y), glaucoma types, number and types of previous surgeries, a higher baseline IOP (30-34 mm Hg), longer intervals between the AGVI and the ERC (1-3y), as well as the extent and location of capsule excision and the use of anti-fibrotic agents. The median age of our study group was 69.5y. We speculate that milder inflammatory reaction in the relatively older population might explain a higher success rate. A prospective comparative study is needed to validate this assumption.

Pseudoexfoliative (PXF) glaucoma (n=5, 36%) was the most common form of glaucoma in our study group. It is typically a more aggressive type of glaucoma that requires more medications, glaucoma surgeries and subsequent revisions^[34]. Its predominance in our study group might limit the real-world generalizability of the results.

Although twelve patients (86%) had no history of glaucoma surgery, 13 (93%) had a history of ophthalmic surgery. We assume that a history of ocular surgery might have contributed to bleb encapsulation in our study group, perhaps due to higher conjunctival vascularization. The median baseline IOP in our study was low (26.9 mm Hg) compared to other studies (30-34 mm Hg). We assume that it may have contributed to the high success rate of our study due to a presumed thinner bleb capsule. The median AGVI-ERC interval was 8.8mo (IQR 3.91-43.67mo). Longer intervals were associated with higher IOP percentage reduction at both 1 (r=-0.51, P=0.063) and 6mo (r=-0.49, P=0.078; Figure 3). It is possible that when surgery is postponed, the reduction of both aqueous humor and cytokine production within the bleb wall might explain this finding. Further studies should be done to confirm these assumptions.

Our study is unique in the extent of capsule excision and its location lateral and parallel to the plate edge. Excision at this specific site is safer in reducing the risk of tube or plate erosion. Unlike Eslami *et al*^[15], who excised a narrow strip of capsule sized 3×3 mm², we excised at least 50% of the entire capsular surface, exerting great care not to injure the valve area. Furthermore, in contrast to Eslami *et al*^[15], who made the surgical incision at the proximal end of the AGV plate, the surgical incision in our study was done beside and away from the plate's margin in order to avoid future plate erosion.

The literature on doses and mitomycin C application in glaucoma procedures and particularly in revision of encysted GDD is scarce^[25]. We used mitomycin C 0.4 mg/mL for 2min in contrast to Eslami et al^[15] who used 0.2 mg/mL for the same period of time. Higher concentration of mitomycin C at the site of operation could explain the increase of our success rate. Eibschitz-Tsimhoni et al^[12] conducted a similar procedure in a different type of failed AGV (type S-2). Their procedure was not described in detail. Mitomycin C was not used during the operation, however, those authors could achieve adequate control of IOP in 73% of the patients within a mean of 330d, perhaps due to excision of the majority of the cyst wall^[12]. We speculate that a comparative study might conclude that there is a benefit to adding intra-bleb injections of mitomycin C or other anti-fibrotic agents to restore bleb function and prevent further fibrosis.

The results of our study show a significant decline in the IOP and AGMs during 6mo of follow-up (Table 2). As expected, the success rates are high at the first postoperative week (92.9%), with a significant decrease in the IOP (mean 14.64 mm Hg, P<0.01) relative to the mean baseline of 26.9 mm Hg (Table 2). This significant decrease can be explained by the large space for drainage created immediately following the operation around the endplate as the result of a large capsule excision. Following one month, during which, cellular proliferation and fibrosis may be expected, the success rate was 85.7%, with no need for additional glaucoma medications. From the third month to the end of follow-up at 6mo, the mean IOP was 16.5-16.7 mm Hg (P<0.01). Our success rate at 6mo was 92.9% (P<0.01) with low numbers of AGMs (2.14; P<0.01).

There was no significant correlation between the IOP percentage reduction and various demographic or clinical factors, such as sex, age, BCVA on admission, AGMs at baseline, or baseline preoperative IOP. We therefore conclude that age above or below 70y, sex, number of AGMs and IOP are not limiting factors in the success rate of ERC.

The ERC procedure as described in detail in our current study is safe, simple, cost-effective and relatively noninvasive. The major advantage of this technique is the sparing of conjunctival tissue for future surgery compared to second GDD implantation and the ability to postpone or possibly even obviate it.

The major limitations of this study are its small sample size, retrospective design, short-term follow-up, predominance of PXF glaucoma that may prevent real-world generalization of the results and the lack of a control group for comparison.

In summary, ERC as demonstrated in this study, has a high success rate combined with a favorable safety profile for shortterm management of AGV failure. This study supports its use as a viable treatment option for failed AGV. A prospective, long-term study with a larger cohort and a comparative control group is required.

ACKNOWLEDGEMENTS

Conflicts of Interest: Davidov B, None; Kurtz S, None; Mohilevtseva I, None; Waisbourd M, None; Rachmiel R, None.

REFERENCES

- 1 Kapetanakis VV, Chan MP, Foster PJ, Cook DG, Owen CG, Rudnicka AR. Global variations and time trends in the prevalence of primary open angle glaucoma (POAG): a systematic review and meta-analysis. *Br J Ophthalmol* 2016;100(1):86-93.
- 2 Weinreb RN, Aung T, Medeiros FA. The pathophysiology and treatment of glaucoma: a review. *JAMA* 2014;311(18):1901-1911.
- 3 Torabi R, Harris A, Siesky B, Zukerman R, Oddone F, Mathew S, Januleviciene I, Vercellin ACV. Prevalence rates and risk factors for primary open angle glaucoma in the middle east. *J Ophthalmic Vis Res* 2021;16(4):644-656.
- 4 George R, Panda S, Vijaya L. Blindness in glaucoma: primary openangle glaucoma versus primary angle-closure glaucoma-a metaanalysis. *Eye (Lond)* 2021.
- 5 Stein JD, Khawaja AP, Weizer JS. Glaucoma in adults-screening, diagnosis, and management: a review. JAMA 2021;325(2):164-174.
- 6 Aref AA, Gedde SJ, Budenz DL. Glaucoma drainage implant surgery. Dev Ophthalmol 2017;59:43-52.
- 7 Gedde SJ, Schiffman JC, Feuer WJ, Herndon LW, Brandt JD, Budenz DL, Tube versus Trabeculectomy Study Group. Treatment outcomes in the Tube Versus Trabeculectomy (TVT) study after five years of followup. *Am J Ophthalmol* 2012;153(5):789-803.e2.
- 8 Freedman J, Iserovich P. Pro-inflammatory cytokines in glaucomatous aqueous and encysted Molteno implant blebs and their relationship to pressure. *Invest Ophthalmol Vis Sci* 2013;54(7):4851-4855.
- 9 Mahale A, Fikri F, Al Hati K, Al Shahwan S, Al Jadaan I, Al Katan H, Khandekar R, Maktabi A, Edward DP. Histopathologic and immunohistochemical features of capsular tissue around failed Ahmed glaucoma valves. *PLoS One* 2017;12(11):e0187506.
- 10 Jung KI, Woo JE, Park CK. Effects of aqueous suppressants and prostaglandin analogues on early wound healing after glaucoma implant surgery. *Sci Rep* 2019;9:5251.
- 11 Lee JY, Park CK, Jung KI. Initial glaucoma medication in the hypertensive phase following Ahmed valve implantation: a comparison

of results achieved using aqueous suppressants and prostaglandin analogs. *J Clin Med* 2020;9(2):416.

- 12 Eibschitz-Tsimhoni M, Schertzer RM, Musch DC, Moroi SE. Incidence and management of encapsulated cysts following Ahmed glaucoma valve insertion. *J Glaucoma* 2005;14(4):276-279.
- 13 Hong CH, Arosemena A, Zurakowski D, Ayyala RS. Glaucoma drainage devices: a systematic literature review and current controversies. Surv Ophthalmol 2005;50(1):48-60.
- 14 Tseng VL, Coleman AL, Chang MY, Caprioli J. Aqueous shunts for glaucoma. *Cochrane Database Syst Rev* 2017;7:CD004918.
- 15 Eslami Y, Fakhraie G, Moghimi S, Zarei R, Mohammadi M, Nabavi A, Yaseri M, Izadi A. Excisional bleb revision for management of failed Ahmed glaucoma valve. *J Glaucoma* 2017;26(12):1144-1148.
- 16 Weinreb S, Cardakli N, Jefferys J, Quigley H. Long-term functional outcomes of glaucoma tube shunt revision surgery. *Ophthalmol Glaucoma* 2019;2(6):383-391.
- 17 Fargione RA, Tansuebchueasai N, Lee R, Tai TYT. Etiology and management of the hypertensive phase in glaucoma drainage-device surgery. Surv Ophthalmol 2019;64(2):217-224.
- 18 Pitukcheewanont O, Tantisevi V, Chansangpetch S, Rojanapongpun P. Factors related to hypertensive phase after glaucoma drainage device implantation. *Clin Ophthalmol* 2018;12:1479-1486.
- 19 Christakis PG, Kalenak JW, Tsai JC, Zurakowski D, Kammer JA, Harasymowycz PJ, Mura JJ, Cantor LB, Ahmed II. The Ahmed versus baerveldt study: five-year treatment outcomes. *Ophthalmology* 2016;123(10):2093-2102.
- 20 Welge-Lüßen U, May CA, Neubauer AS, Priglinger S. Role of tissue growth factors in aqueous humor homeostasis. *Curr Opin Ophthalmol* 2001;12(2):94-99.
- 21 Teller P, White TK. The physiology of wound healing: injury through maturation. *Surg Clin North Am* 2009;89(3):599-610.
- 22 Jung KI, Lee SB, Kim JH, Park CK. Foreign body reaction in glaucoma drainage implant surgery. *Invest Ophthalmol Vis Sci* 2013;54(6):3957-3964.
- 23 Yazdani S, Doozandeh A, Pakravan M, Ownagh V, Yaseri M. Adjunctive triamcinolone acetonide for Ahmed glaucoma valve

implantation: a randomized clinical trial. *Eur J Ophthalmol* 2017;27(4):411-416.

- 24 Yazdani S, Mahboobipour H, Pakravan M, Doozandeh A, Ghahari E. Adjunctive mitomycin C or amniotic membrane transplantation for Ahmed glaucoma valve implantation: a randomized clinical trial. J Glaucoma 2016;25(5):415-421.
- 25 Wolters JEJ, van Mechelen RJS, Al Majidi R, Pinchuk L, Webers CAB, Beckers HJM, Gorgels TGMF. History, presence, and future of mitomycin C in glaucoma filtration surgery. *Curr Opin Ophthalmol* 2021;32(2):148-159.
- 26 Pakravan M, Rad SS, Yazdani S, Ghahari E, Yaseri M. Effect of early treatment with aqueous suppressants on Ahmed glaucoma valve implantation outcomes. *Ophthalmology* 2014;121(9):1693-1698.
- 27 Yadgari M, Hassanpour K, Vafaei F. The role of primary needle revision after Ahmed glaucoma valve (AGV) implantation. *Int Ophthalmol* 2021;41(1):99-105.
- 28 Nilforushan N, Yadgari M, Jazayeri AA, Karimi N. Evaluation of success after second Ahmed glaucoma valve implantation. *Indian J Ophthalmol* 2016;64(3):206-210.
- 29 Francis BA, Fernandes RAB, Akil H, Chopra V, Diniz B, Tan J, Huang A. Implantation of a second glaucoma drainage device. *Graefes Arch Clin Exp Ophthalmol* 2017;255(5):1019-1025.
- 30 Anand A, Tello C, Sidoti PA, Ritch R, Liebmann JM. Sequential glaucoma implants in refractory glaucoma. Am J Ophthalmol 2010;149(1):95-101.
- 31 Semchyshyn TM, Tsai JC, Joos KM. Supplemental transscleral diode laser cyclophotocoagulation after aqueous shunt placement in refractory glaucoma. *Ophthalmology* 2002;109(6):1078-1084.
- 32 Välimäki J, Tuulonen A, Airaksinen PJ. Capsule excision after failed Molteno surgery. *Ophthalmic Surg Lasers* 1997;28(5):382-386.
- 33 Shah AA, WuDunn D, Cantor LB. Shunt revision versus additional tube shunt implantation after failed tube shunt surgery in refractory glaucoma. *Am J Ophthalmol* 2000;129(4):455-460.
- 34 Tekin K, Inanc M, Elgin U. Monitoring and management of the patient with pseudoexfoliation syndrome: current perspectives. *Clin Ophthalmol* 2019;13:453-464.